## Original Article

#### DOI: 10.29054/APMC/19.752

## Diagnostic Accuracy of Ultrasound in Detecting Ureteric Stone Keeping Non-Enhanced CT as Gold Standard

Mehboobul Wahab, Kifayat Tariq, Muhammad Ishtiaq, Kamran Ahmad, Muhammad Aslam

### ABSTRACT

**Background:** Urolithiasis is common presentation to surgical department and the diagnosis of this is necessary for the early diagnosis of the location and presence of ureteric stones. **Objective:** To determine the sensitivity of trans-abdominal ultrasound in detecting stone in ureter. **Study Design:** Cross-sectional study. **Settings:** Urology department of Institute Kidney Disease, Peshawar Pakistan. **Duration:** 1st February 2019 to 31st July 2019. **Methodology:** All the patients with suspected renal colic presenting to urology department were included in the study. All those patients with any previous history of ureteric surgery or documented presence of ureteric stone were excluded from the study. Ultrasound was done focusing on the ureter of both sides of the patient. Then it was sent for non-enhanced CT scan using Acquilion multi slice (64) CT scanner. The results of the CT scan were interpreted by another consultant radiologist. **Results:** Total of 80 patients were examined. Mean age of the patient was 36.47± 8.243 years. Female were 43 (53.8%) while male were 37 (46.3%). The trans-abdominal ultrasound was having sensitivity of 69.64%, specificity of 66.6%, PPV of 82.92%, NPV of 48.48% and accuracy of 68.75% for detecting the ureteric stone. **Conclusion:** The ultrasound abdomen for diagnosis of ureteric stone have a greater positive predictive value but the sensitivity is comparable with other result.

Keywords: Ureteric stone, Non-enhanced CT scan, Trans-abdominal Ultrasound

 Corresponding Author
 Submitted for Publication: 01-08-2019
 Accepted for Publication: 28-09-2019

 DR. MEHBOOBUL WAHAB, Senior Medical Officer, Urology, Institute of Kidney Diseases, Peshawar-Pakistan
 Contact / Email: +92 333-9704967, mehboobulwahab@gmail.com

Citation: Wahab M, Tariq K, Ishtiaq, Ahmad K, Aslam M. Diagnostic Accuracy of Ultrasound in Detecting Ureteric Stone Keeping Non-Enhanced CT as Gold Standard. APMC 2019;13(3):223-225.

#### **INTRODUCTION**

Urolithiasis is the stone in the ureteric pathways. It is a common cause of urological outpatient load or any surgical emergency department.<sup>1,2</sup>

Its prevalence in different ethnic groups in a study have been shown 29.5% of Egyptians, 24.9% of Pakistani, 23.3% of Indian, 20.5% of Yemeni, 17.6% of Sudanese, 16.2 of Bangladeshi and 7.4% of Saudi Arabian.<sup>3</sup>

The initial diagnosis and then treatment are necessary to relieve the patient from the colicky pain associated with it. Nonenhanced CT scan is being evolved as the investigation of choice because of the sensitivity of 96-100% and specificity of 96-100%.<sup>2,4,5</sup> Because of this Non-enhanced CT scan is consider as the gold standard in detecting stone in the urinary tract.<sup>1,2,6</sup>

In the past the commonly methods for detecting such stone used was plan X-ray KUB, Ultrasound and even some time the intravenous urography. The ultrasound detection of ureteric stone in nineties was having sensitivity of up to 37%<sup>7</sup>. However due to the advance in technology and further improvement in ultrasound machines and transducers the detection of ureteric stone has reported that 98.3% of sensitivity and 100% of specificity.<sup>8</sup>

Due to new technology the sonography sensitivity has reached to higher level. A further study for its confirmation should be carried out to confirm this method and to develop the protocol of using ultrasound abdomen for detecting these stones.

## **METHODOLOGY**

Study Design: Cross-sectional study.

**Settings:** Urology department of Institute Kidney Disease, Peshawar Pakistan.

Duration: 1st February 2019 to 31st July 2019.

**Inclusion Criteria:** All those patients with ureteric colic presenting to urology department were included in the study. Ureteric colic was considering the type of pain which was like spasmodic having a wave pattern which is severe in the right or left flank region.

**Exclusion Criteria:** All those patients with any previous history of ureteric surgery or known documented presence of ureteric stone were excluded from the study.

**Methods:** The study was approved from the ethical committee of the Hayatabad medical complex, Peshawar.

**Data Collection:** The patients were first stabilized in the hospital with antispasmodic medication. Care of the bladder and bowl was done. Then the patients were sent for ultrasound of the abdomen, specially focusing on the ureters of both sides of the patient. The ultrasound was done by a single consultant radiologist using the Toshiba Nemio XG® Doppler ultrasound scanner with 4.2MHz frequency transducer. Both the kidneys were initially observed in all respected (sagittal and coronal) planes. Then Ureters were traced down to bladder and looking carefully to ureterovesical junction.

Then the patient was sent for non-enhanced CT scan using Acquilion multi slice (64) CT scanner. The result of the CT scan was interrupted by another consultant radiologist.

## RESULTS

Total of 80 patients were reviewed with age range from 22 years to 61 years with a mean age of the patient was  $36.47 \pm 8.243$  years (Table 1).

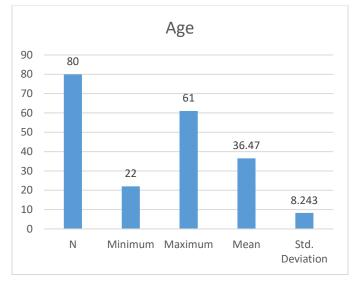

## Figure 1: Mean age

Most of the patients were in age range from 30 to 42 years 53 (66.3%). The smaller number of patients was in age greater than 42 years which was 13 (16.3%) (Table 2).

#### Table 2: Age distribution

|       |                 | Frequency | Percent |
|-------|-----------------|-----------|---------|
|       | Less than 30    | 14        | 17.5%   |
| Valid | 30 to 42 years  | -         | 66.3%   |
| Valid | greater than 42 |           | 16.3%   |
|       | Total           |           | 100.0%  |

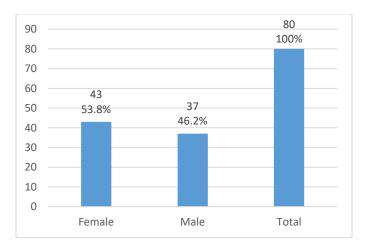

Female were 43 (53.8%) while male was 37 (46.3%) (Figure 2).

## Figure 2: Gender distribution

On ultrasound, 47 (58.8%) were positive for ureteric stone while 33 (41.3%) were negative for stone in the ureter (Table 4). On CT scan 56 (70.0%) were positive for ureteric stone while 24

(30.0%) were negative for stone (p value 0.003). The transabdominal ultrasound was having sensitivity of 69.64%, specificity of 66.6%, PPV of 82.92%, NPV of 48.48% and accuracy of 68.75% (Table 3).

|       |          |            | СТ       |       | Total   | Divolue |
|-------|----------|------------|----------|-------|---------|---------|
|       |          | Positive   | Negative | Total | P value |         |
| US    | Positive | Count      | 39       | 8     | 47      |         |
|       |          | % of Total | 48.8%    | 10.0% | 58.8%   |         |
|       | Negative | Count      | 17       | 16    | 33      | 0.003   |
|       |          | % of Total | 21.3%    | 20.0% | 41.3%   |         |
| Total |          | Count      | 56       | 24    | 80      |         |
|       |          | % of Total | 70.0%    | 30.0% | 100.0%  |         |

# Table 3: Ultrasound (US) versus CT detection (CT) of stone Cross-tabulation

## DISCUSSION

Renal colic is a common emergency presenting to urology department. The American guideline say the CT scan as first choice for ureteric stone diagnosis while European says the ultrasound as the initial modality.<sup>9-11</sup> Non contrast CT of low dose can predict the site and size of the calculus more accurately with diagnosis other causes of abdominal pain like appendicitis, intestinal obstruction or any other things related to kidneys.

The mean age in our study was  $36.47 \pm 8.243$  years which was coincide with the age found by Maryam et al. which was  $35.69 \pm 5.91$  years.<sup>12</sup> A larger proportion of patient in our study was in age range of 30 to 42 years (66.3%) than those observed by Maryam et al. in which 46.9% of patients were in 31-45 years age group.<sup>12</sup> In our study the female were 43 (53.8%) while male was 37 (46.3%).

The sensitivity, specificity, PPV, NPV and accuracy of ultrasound found in this study was 69.64%, 66.6%, 82.92%, 48.48% and 68.75% respectively. Toru et al done the same type of study on 856 patients who showed ultrasound sensitivity of 78.9% and a specificity of 83.7%.<sup>13</sup> So our study result correlate with those by Toru et al. Maryam et al find out the sensitivity 69.64%, specificity 66.6%, PPV 82.92%, NPV 48.48% and accuracy 68.75% which also similar to our results.

## CONCLUSION

The ultrasound abdomen for diagnosis of ureteric stone has a greater positive predictive value but the sensitivity is comparable with other result.

## **CONFLICT OF INTREST**

There is no conflict of interest in this study.

#### REFERENCES

 Ripollés T, Agramunt M, Errando J, Martínez MJ, Coronel B, Morales M. Suspected ureteral colic: plain film and sonography vs unenhanced helical CT. A prospective study in 66 patients. Eur Radiol. 2004;14(1):129-36.

- Tamm EP, Silverman PM, Shuman WP. Evaluation of the patient with flank pain and possible ureteral calculus. Radiology. 2003;228(2):319-29.
- Ahmad F, Nada MO, Farid AB, Haleem M, Razack S. Epidemiology of urolithiasis with emphasis on ultrasound detection: A retrospective analysis of 5371 cases in Saudi Arabia. Saudi J Kidney Dis Transpl. 2015;26(2):386.
- Smith R, Verga M, McCarthy S, Rosenfield A. Diagnosis of acute flank pain: value of unenhanced helical CT. AJR Am J Roentgenol. 1996 Jan;166(1):97-101.
- Boulay I, Holtz P, Foley WD, White B, Begun FP. Ureteral calculi: diagnostic efficacy of helical CT and implications for treatment of patients. AJR Am J Roentgenol. 1999;172(6):1485-90.
- Palmer JS, Donaher ER, O'RIORDAN MA, Dell KM. Diagnosis of pediatric urolithiasis: role of ultrasound and computerized tomography. J Urol. 2005;174(4 Pt 1):1413-6.
- 7. Aslaksen A, Göthlin J. Ultrasonic diagnosis of ureteral calculi in patients with acute flank pain. Eur J Radiol. 1990;11(2):87-90.

- Park SJ, Yi BH, Lee HK, Kim YH, Kim GJ, Kim HC. Evaluation of Patients with Suspected Ureteral Calculi Using Sonography as an Initial Diagnostic Tool. J Ultrasound Med. 2008;27(10):1441-50.
- Coursey CA, Casalino DD, Remer EM, Arellano RS, Bishoff JT, Dighe M, et al. ACR Appropriateness Criteria® acute onset flank pain–suspicion of stone disease. Ultrasound Q. 2012;28(3):227-33.
- Fulgham PF, Assimos DG, Pearle MS, Preminger GM. Clinical effectiveness protocols for imaging in the management of ureteral calculous disease: AUA technology assessment. J Urol. 2013;189(4):1203-13.
- Türk C, Petřík A, Sarica K, Seitz C, Skolarikos A, Straub M, et al. EAU guidelines on interventional treatment for urolithiasis. Eur Urol. 2016;69(3):475-82.
- Javed M. Diagnostic Accuracy of Trans-Abdominal Ultrasonography in Urolithiasis, keeping CT KUB as Gold Standard. JIMDC. 2018;7(3):204-7.
- Kanno T, Kubota M, Sakamoto H, Nishiyama R, Okada T, Higashi Y, et al. The Efficacy of Ultrasonography for the Detection of Renal Stone. Urology. 2014;84(2):285-8.

## **AUTHORSHIP AND CONTRIBUTION DECLARATION**

| AUTHORS                                | Contribution to The Paper                         | Signatures |
|--|---|------------|
| Dr. Mehboobul Wahab                    |   |            |
| Senior Medical Officer, Urology        | Manuscript Writing, Data Collection, Final Layout | Mula       |
| Institute of Kidney Diseases, Peshawar |   | <u> </u>   |
| Dr. Kifayat Tariq                      |   | 10 to      |
| Senior Medical Officer, Urology        | Data Collection & Introduction Writing            | and -      |
| Institute of Kidney Diseases, Peshawar |   |            |
| Dr. Muhammad Ishtiaq                   |   | $\cap$     |
| Senior Medical Officer, Urology        | Data Collection & Introduction Writing            | là a       |
| Nowshera Medical College, Nowshera     |   | - Chent    |
| Dr. Kamran Ahmad                       |   | 10- D      |
| Senior Medical Officer, Urology        | Data Collection & Methodology                     | A Rad      |
| Nowshera Medical College, Nowshera     |   |            |
| Dr. Muhammad Aslam                     |   | N D        |
| Trainee Medical Officer, Urology       | Data Analysis & Discussion                        | Www.       |
| Institute of Kidney Diseases, Peshawar |   |            |
| Dr. Sahib Khan                         |   | 00 12      |
| Trainee Medical Officer, Urology       | Data Analysis                                     | No Con     |
| Khyber Teaching Hospital, Peshawar     |   | -          |